PPLMER 1997
ISSN 1077-1042

Pediatric Pathology & Laboratory Medicine

Journal of the
Society for Pediatric Pathology

Affiliated with the
International Paediatric Pathology Association

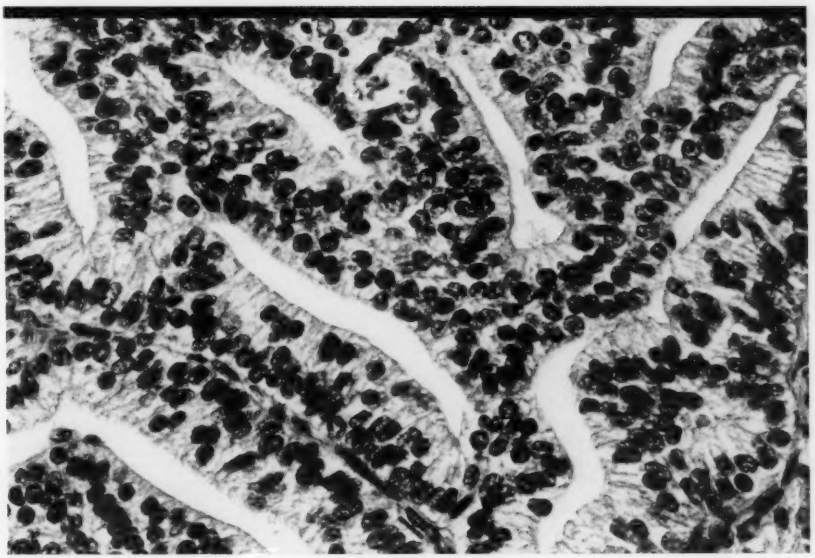

Taylor & Francis
Publishers since 1798

Volume 17 1997

Pediatric Pathology & Laboratory Medicine

FOUNDING EDITOR

William A. Blanc, M.D.

EDITOR-IN-CHIEF

D. R. Benjamin, M.D.

Department of Pathology (CH-37)
Children's Hospital and Medical Center
4800 Sand Point Way, NE, Seattle, WA 98105

ASSOCIATE EDITORS

Jocelyn M. Hicks
Children's National Medical Center, 111 Michigan Avenue, NW, Washington, DC 20010

Cheryl M. Coffin
Primary Children's Medical Center, Department of Pathology, 100 North Medical Drive, Salt Lake City, UT 84113-1100

A. Julian Garvin
Department of Pathology and Laboratory Medicine, 171 Ashley Avenue, Charleston, SC 29425

EDITORIAL BOARD

D. A. Applegarth Vancouver; **F. B. Askin** Baltimore; **J. P. Barbet** Paris; **J. B. Beckwith** Loma Linda; **D. M. O. Becroft** Auckland; **K. Benirschke,** San Diego; **P. J. Berry** Bristol; **L. Boccon-Gibod** Paris; **R. P. Bolande** Greenville; **A. Bourne** North Adelaide; **K. E. Bove** Cincinnati; **J. Briner** Zürich; **A. P. Carranza** San Jose, Costa Rica; **C. W. Chow** Victoria, Australia; **E. Cutz** Toronto; **B. Dahms** Cleveland; **L. P. Dehner** St. Louis; **D. J. deSa** Hamilton; **J. E. Dimmick** Vancouver; **R. Drut** Buenos Aires; **M. Dunne** Detroit; **B. E. Favara** St. Petersburg; **M. J. Finegold** Houston; **D. Gaillard** Reims; **E. Gilbert-Barness** Tampa; **F. Gonzales-Crussi** Chicago; **J. Hata** Tokyo; **S. A. Heifetz** Indianapolis; **R. Jaffe** Pittsburgh; **V. V. Joshi** Greenville; **R. O. C. Kaschula** Rondebosch; **J. W. Keeling** Edinburgh; **H. F. Krous** San Diego; **J. Las Heras** Santiago; **D. Lehotay** Toronto; **G. Lockitch** Vancouver; **N. L. C. Luban** Washington; **K. Misugi** Yokohama; **T. J. Pysher** Salt Lake City; **J. Rapola** Helsinki; **H. S. Rosenberg** Houston; **D. Schmidt** Mannheim; **D. B. Singer** Providence; **J. T. Stocker** Washington, DC; **T. J. Triche** Los Angeles; **M. A. Valdés-Dapena** Miami; **A. G. Weinberg** Dallas; **J. S. Wigglesworth** London; **C. L. Witzleben** Swathmore; **D. Worthington** Birmingham; **B. M. Wozniewicz** Warsaw; **E. J. Yunis** Pittsburgh

Abstracted and/or Indexed in: Cambridge Scientific Abstracts, Current Contents Clinical Medicine, Excerpta Medica, Index Medicus, Medline, Pathdex, Research Alert, Science Citation Index, and Scisearch.

Editorial Office: Denis R. Benjamin, M.D., Department of Pathology (CH-37), Children's Hospital, 4800 Sand Point Way, NE, Seattle, Washington 98105. Phone (425) 526-2103; fax (425) 527-3840; e-mail DBENJAM@U.WASHINGTON.EDU.

Publishing and Production Offices: Taylor & Francis, 1101 Vermont Ave., N.W., Suite 200, Washington, DC 20005-3521, phone (202) 289-2174, fax (202) 289-3665, Joyce A. Evans, Production Editor. **Advertising Office:** 1900 Frost Rd., Suite 101, Bristol, PA 19007, phone (215) 785-5800, fax (215) 785-5515; Emily Kalata, Advertising Coordinator. **Subscriptions Office:** 1900 Frost Rd., Suite 101, Bristol, PA 19007, phone (215) 785-5800, fax (215) 785-5515; or Taylor & Francis Ltd., Rankine Rd., Basingstoke, Hampshire RG24 8PR, UK, phone +44-1256-840366, fax +44-1256-479438.

Pediatric Pathology & Laboratory Medicine (ISSN 1077-1042) is published bimonthly by Taylor & Francis Ltd., 1 Gunpowder Square, London EC4A 3DE, UK. Annual 1997 institutional subscription £302, US $499. Personal subscription rate £110, US $182, available to home address only and must be paid for by personal check or credit card.

Periodicals postage paid at Jamaica, NY 11431. U.S. Postmaster: Send address changes to Pediatric Pathology, Publications Expediting Services, 200 Meacham Avenue, Elmont, NY11003. Air freight and mailing in the USA by Publications Expediting, Inc., 200 Meacham Avenue, Elmont, NY 11003.

Dollar rates apply to subscribers in all countries except the UK and the Republic of Ireland, where the sterling price applies. All subscriptions are payable in advance and all rates include postage. Subscriptions are entered on an annual basis, i.e., January to December. Payment may be made by sterling check, dollar check, international money order, National Giro, or credit card (AMEX, VISA, Mastercard/Access).

Orders originating in the following territories should be sent directly to: **India**—Universal Subscription Agency Pvt. Ltd., 101-102 Community Centre, Malviya Nagar Extn., Post Bag No. 8, Saket, New Delhi. **Japan**—Kinokuniya Company Ltd., Journal Department, P.O. Box 55, Chitose, Tokyo 156. **USA, Canada, and Mexico**—Taylor & Francis, 1900 Frost Road, Suite 101, Bristol, PA 19007, USA. **UK and all other territories**—Taylor & Francis, Ltd., Rankine Road, Basingstoke, Hampshire RG24 8PR, England.

Copyright © 1997 Taylor & Francis. All rights reserved. Authors are responsible for obtaining permission to reproduce copyrighted material from other sources and are required to sign an agreement for the transfer of copyright to the publisher. Printed in the United States of America. Authorization to photocopy items for internal or personal use, or the internal or personal use of specific clients, is granted by Taylor & Francis for libraries and other users registered with the Copyright Clearance Center (CCC) Transactional Reporting Service, provided that the base fee of $12.00 per copy, plus .00 per page is paid directly to CCC, 222 Rosewood Drive, Danvers, MA 01923, USA.

The publisher assumes no responsibility for any statements of fact or opinion expressed in the published papers. The appearance of advertising in this journal does not constitute an endorsement or approval by the publisher, the Society for Pediatric Pathology, the International Paediatric Pathology Association, the editor, or the editorial board of the quality or value of the product advertised or of the claims made for it by its manufacturer. **Pediatric Pathology & Laboratory Medicine** is owned by Taylor & Francis.

♾ The paper in this publication meets the requirements of the ANSI Standard Z39.48-1984 (Permanence of Paper), effective with Volume 12, Number 1, 1992.

Pediatric Pathology & Laboratory Medicine

CONTENTS Volume 17, Number 1 1997

EDITORIAL: Reengineering the Clinical Laboratory iii

ORIGINAL ARTICLES

NEUROCRISTOPATHY: Its Growth and Development in 20 Years □ Robert P. Bolande 1

HISTOLOGIC FEATURES OF CHORIOAMNION MEMBRANE RUPTURE: Development of Methodology □ R. W. Bendon, O. Faye-Petersen, Z. Pavlova, F. Qureshi, N. Elder, A. Das, J. Hauth, D. McNellis, B. Mercer, and M. Miodovnik 27

ONCOPROTEINS AND TUMOR SUPPRESSOR PROTEINS IN CONGENITAL SACROCOCCYGEAL TERATOMAS □ Božo Krušlin, Reno Hrašćan, Spomenka Manojlović, and Krešimir Pavelić 43

JUVENILE LARYNGEAL PAPILLOMATOSIS IN A PEDIATRIC POPULATION: A Clinicopathologic Study □ Gino R. Somers, Sepehr N. Tabrizi, Anthony J. Borg, Suzanne M. Garland, and C. W. Chow 53

IMMUNOHISTOCHEMICAL DISTRIBUTION OF VASCULAR ENDOTHELIAL GROWTH FACTOR IN THE HUMAN PLACENTA ASSOCIATED WITH HYDROPS FETALIS □ Sachiko Shiraishi, Naoko Kinukawa, Hitoo Nakano, and Katsuo Sueishi 65

SUDDEN INFANT DEATH SYNDROME: Postmortem Findings of Nicotine and Cotinine in Pericardial Fluid of Infants in Relation to Morphological Changes and Position at Death □ Jovan Rajs, Petra Råsten-Almqvist, Geir Falck, Staffan Eksborg, and Bo S. Andersson 83

TRISOMY 8 IS A CHARACTERISTIC FINDING IN PLEUROPULMONARY BLASTOMA □ Robert Novak, Sarada Dasu, Dimitris Agamanolis, William Herold, James Malone, and John Waterson 99

(continued)

CASE REPORTS

UNUSUAL CEREBELLAR GANGLIOGLIOMA WITH MARKED CYTOLOGIC ATYPIA □ Venita Jay and Mark Greenberg 105

PSEUDOMELANOSIS DUODENI IN AN ADOLESCENT MALE: Case Report and Review of the Literature □ Siegfried Pueblitz, Robert H. Squires, and Charles F. Timmons 115

ALVEOLAR CAPILLARY DYSPLASIA: Lung Biopsy Diagnosis, Nitric Oxide Responsiveness, and Bronchial Generation Count □ Wilma Sirkin, Brendan P. O'Hare, Peter N. Cox, Don Perrin, Ernest Cutz, and Meredith M. Silver 125

RARE VARIANT OF TOTAL ANOMALOUS PULMONARY VENOUS CONNECTION: Intrapulmonary Drainage of One Lung by the Other—A Case Report and Review of the Literature □ Jin Haeng Chung, Yeon-Lim Suh, Heung Jae Lee, I-Seok Kang, Yeon Hyeon Choe, and Howe Jung Ree 133

COEXISTENT T-CELL LYMPHOBLASTIC LYMPHOMA AND AN ATYPICAL MYELOPROLIFERATIVE DISORDER ASSOCIATED WITH t(8;13)(p21;q14) □ Gino R. Somers, Howard Slater, Steven Rockman, Henry Ekert, Melissa C. Southey, C.W. Chow, Jane E. Armes, and Deon J. Venter 141

EMBOLISM OF FETAL BRAIN TISSUE TO THE LUNGS AND THE PLACENTA □ Rebecca N. Baergen, Manuel M. Castillo, Blesilda Mario-Singh, Arthur J. Stehly, and Kurt Benirschke 159

BOOK REVIEW 169

Pediatric Pathology & Laboratory Medicine

CONTENTS Volume 17, Number 2 1997

INVITED REVIEW

GASTROINTESTINAL MANIFESTATIONS IN PEDIATRIC AIDS □ Ellen Kahn 171

ORIGINAL ARTICLES

NEPHROGENIC RESTS AND RENAL ABNORMALITIES IN BRACHMANN-DE LANGE SYNDROME □ A. K. Charles, H. J. Porter, V. Sams, and P. Lunt 209

CONGENITAL ALVEOLAR PROTEINOSIS IN THE NETHERLANDS: A Report of Five Cases with Immunohistochemical and Genetic Studies on Surfactant Apoproteins □ Alfred A. de la Fuente, Wim F. Voorhout, and Daphne E. deMello 221

GENE ALTERATIONS AND APOPTOSIS IN RHABDOMYOSARCOMA □ Françoise Boman, Didier Brel, Laurent Antunes, Zaïtouna Alhamany, Jean Floquet, and Liliane Boccon-Gibod 233

DIAGNOSIS OF CONGENITAL CYTOMEGALOVIRUS INFECTION BY EXAMINATION OF PLACENTA: Application of Polymerase Chain Reaction and in Situ Hybridization □ Keiichi Ozono, Sotaro Mushiake, Toshikazu Takeshima, and Masahiro Nakayama 249

CELLULAR EXPRESSION OF ADHESION FACTORS IN CHILDHOOD RHABDOMYOSARCOMA □ Benjamin R. Saxon, Roger W. Byard, and Ping Han 259

MARKERS OF VIRULENCE AMONG PROSPECTIVELY ACQUIRED PUTATIVE ENTEROPATHOGENIC *ESCHERICHIA COLI* SEROGROUPS □ Nevio Cimolai, Anne C. H. Cheong, and Colleen Trombley 267

(continued)

ASSESSMENT OF PULMONARY AND INTRATHYMIC HEMOSIDERIN DEPOSITION IN SUDDEN INFANT DEATH SYNDROME □ R. W. Byard, W. A. Stewart, S. Telfer, and S. M. Beal 275

CASE REPORTS

PERIANAL EPENDYMOMA PRESENTING IN THE NEONATAL PERIOD □ Eric M. Webber, Robert B. Fraser, Lothar Resch, and Michael Giacomantonio 283

CYSTIC RENAL LYMPHANGIECTASIA: A Distinctive Clinicopathologic Entity in the Pediatric Age Group □ Susan C. Simonton, Daniel A. Saltzman, William Brennom, Michael Pergament, Gordon Drake, Alan Sinaiko, and John R. Priest 293

INFANTILE MYOFIBROMATOSIS WITH HEMANGIOPERICYTOMA-LIKE FEATURES OF THE TONGUE: A Case Study Including Ultrastructure □ Margret S. Magid, Wallace G. Campbell, Jr., Sutini Ngadiman, Thomas A. Godwin, and Robert Ward 303

ABNORMAL VASCULATURE OF THE LIVER IN THORACOPAGUS TWINS: Case Report □ Rowena Spencer, William H. Robichaux, and Jeong-Wook Seo 315

LETTER TO THE EDITOR: Diagnosis of Hirschsprung's Disease □ Diane M. Maia 329

LETTER TO THE EDITOR: Intrahepatic Portal Tracts Abnormalities Associated with Anomalous Venous Connections □ Ricardo Drut and Marta C. Cohen 331

LETTER TO THE EDITOR: Ossifying Renal Tumor of Infancy □ A. K. Charles, P. J. Berry, M. R. L. Joyce, and C. E. Keen 332

Pediatric Pathology & Laboratory Medicine

CONTENTS Volume 17, Number 3 1997

INVITED REVIEW

ENTEROPATHIES ASSOCIATED WITH PROTRACTED DIARRHEA OF INFANCY: Clinicopathological Features, Cellular and Molecular Mechanisms □ Ernest Cutz, Philip M. Sherman, and Geoffrey P. Davidson 335

ORIGINAL ARTICLES

"POLYPHENOTYPIC" TUMORS IN THE CENTRAL NERVOUS SYSTEM: Problems in Nosology and Classification □ Venita Jay, Vern Edwards, William Halliday, James Rutka, and Robert Lau 369

EPSTEIN-BARR VIRUS PCR CORRELATED WITH VIRAL HISTOLOGY AND SEROLOGY IN PEDIATRIC LIVER TRANSPLANT PATIENTS □ Beverly Barton Rogers, Colleen Conlin, Charles F. Timmons, D. Brian Dawson, Karen Krisher, and Walter S. Andrews 391

SEX CHROMOSOME DETERMINATION IN EXTRAGONADAL TERATOMAS BY INTERPHASE CYTOGENETICS: Clues to Histogenesis □ Hubert Wagner, Gustavo Bruno Baretton, Karin Schneiderbanger, Andreas Nerlich, Karl Bise, and Udo Löhrs 401

COMPARISON OF NEUROPEPTIDE Y, PROTEIN GENE PRODUCT 9.5, AND ACETYLCHOLINESTERASE IN THE DIAGNOSIS OF HIRSCHSPRUNG'S DISEASE □ Daniel A. Galvis and Eduardo J. Yunis 413

PATHOLOGY OF LONG-CHAIN 3-HYDROXYACYL-COA DEHYDROGENASE DEFICIENCY CAUSED BY THE G1528C MUTATION □ Tiina Tyni, Juhani Rapola, Anders Paetau, Aarno Palotie, and Helena Pihko 427

(continued)

CASE REPORTS

RAPIDLY PROGRESSIVE T CELL LYMPHOMA PRESENTING AS ACUTE RENAL FAILURE: Case Report and Review of the Literature □ Thomas S. Neuhauser, Kristen Lancaster, Robert Haws, Dennis Drehner, Margaret L. Gulley, Jack H. Lichy, and Jeffery K. Taubenberger 449

LANGERHANS' CELL GRANULOMA CONFINED TO THE BILE DUCT □ Laura S. Finn and Ronald Jaffe 461

HYPEREOSINOPHILIC SYNDROME AND MYOCARDIAL INFARCTION IN A 15-YEAR-OLD □ Alan E. Rauch, Kristina M. Amyot, Harry G. Dunn, Bernard Ng, and George Wilner 469

AUTOPSY FINDINGS IN THE WOLCOTT-RALLISON SYNDROME □ Claire M. Thornton, D.J. Carson, and Fiona J. Stewart 487

CROHN'S DISEASE OF THE PREPUCE IN A 12-YEAR-OLD BOY: A Case Report and Review of the Literature □ Susan S. Phillips, D. Bruce Baird, Vijay V. Joshi, Allan J. Rosenberg, and Edward O. Janosko 497

DEEP JUVENILE XANTHOGRANULOMA: An Unusual Presentation □ U. Neveling, L. B. Kahn, E. Valderrama, M. Poustchi-Amin, D. Uckan, and A. Shende 503

ABSTRACTS: Papers from the Interim Meeting of the Society for Pediatric Pathology 513

LETTER TO THE EDITOR: Rosai-Dorfman Disease and Juvenile Xanthogranuloma □ José A. Jiménez-Heffernan, David Hardisson, José Gutierrez, and Félix Contreras 527

LETTER TO THE EDITOR: Yellow-Orange Intervertebral Disks in Chronic Obstructive Jaundice in Children □ Benjamin H, Landing 530

LETTER TO THE EDITOR: Melanoblastoma is a Misnomer □ Stewart F. Cramer 532

ANNOUNCEMENT 535

Pediatric Pathology & Laboratory Medicine

CONTENTS Volume 17, Number 4 1997

ACKNOWLEDGMENTS iii

EDITORIAL: Point-of-Care Testing—The Cost of Convenience v

ORIGINAL ARTICLES

REDUCED INFERIOR OLIVARY NEURON NUMBER IN EARLY DOWN SYNDROME □ Stanislaw Sadowinski Pine, Benjamin H. Landing, and William R. Shankle 537

INFLAMMATORY CYTOKINE mRNAs IN SURGICAL SPECIMENS OF NECROTIZING ENTEROCOLITIS AND NORMAL NEWBORN INTESTINE □ Rose M. Viscardi, Nancy H. Lyon, Chen-Chih J. Sun, J. Richard Hebel, and Jeffrey D. Hasday 547

CELL POPULATIONS IN THE BONE MARROW OF GUINEA PIG FETUSES WITH INTRAUTERINE GROWTH RETARDATION □ Linda M. Ernst, M. Melinda Sanders, Carolyn M. Salafia, and Anthony M. Carter 561

OPPORTUNISTIC INFECTIONS IN PEDIATRIC HIV INFECTION: A Study of 74 Autopsy Cases from Latin America □ The Latin American AIDS Pathology Study Group 569

CASE REPORTS

MALIGNANCY METASTATIC TO THE PRODUCTS OF CONCEPTION: A Case Report with Literature Review □ Jeanne Ackerman and Enid Gilbert-Barness 577

HYALINE CARTILAGE AT PORTA HEPATIS IN EXTRAHEPATIC BILIARY ATRESIA □ L. David Mirkin and A. S. Knisely 587

DISSEMINATED CALCIFICATION WITH PREDOMINANT MUSCLE AND CEREBRAL INVOLVEMENT IN A CHILD WITH ACQUIRED IMMUNODEFICIENCY SYNDROME: A Case Report □ Jinsong Liu, Muhammadsamir A. Sulh, David Zagzag, Richard Reuben, and M. Alba Greco 593

(*continued*)

HEPATOCELLULAR CARCINOMA FOLLOWING NEONATAL HEPATITIS □ Lynette Moore, Anthony J. Bourne, David J. Moore, Henry Preston, and Roger W. Byard **601**

MUCOSAL CALCIFIED NODULE OF THE HARD PALATE IN AN INFANT: Case Report and Review of the Literature □ M. Nasir Afzal, Silvia Dancea, and Joseph de Nanassy **611**

LYMPHANGIOMATOSIS OF THE BODY WALL: A Report of Two Cases Associated with Chylothorax and Fatal Outcome □ Philippe Moerman, Chris Van Geet, and Hugo Devlieger **617**

SKELETAL ABNORMALITIES IN MECKEL SYNDROME □ Jonathan Shanks, Bronwyn Kerr, Sarah A. Russell, Helen Kingston, and Lynette Moore **625**

LYMPHANGIOMA OF THE RIGHT KIDNEY IN AN INFANT BOY □ R. F. Caduff, M. G. Schwöbel, U. V. Willi, and J. Briner **631**

MONOAMNIOTIC TWINS DELIVERED LIVEBORN WITH A FORKED UMBILICAL CORD □ Robert B. Fraser, Robert M. Liston, Deborah L. Thompson, and James R. Wright, Jr. **639**

MAJOR HISTOCOMPATIBILITY COMPLEX CLASS II DEFICIENCY NEEDS AN EARLY DIAGNOSIS: Report of a Case □ D. Canioni, N. Patey, B. Cuenod, M. Benkerrou, and N. Brousse **645**

RIGHT-SIDED HIGH ORIGIN OF DIAPHRAGM ASSOCIATED WITH ACCESSORY LOBE OF LIVER, LOBULATED RIGHT ATRIAL APPENDAGE, AND IPSILATERAL PHRENIC NERVE HAMARTOMA: A Case Report □ John Kasznica, Richard Van Praagh, and Abraham T. Philip **653**

HEPATIC HETEROTOPIAS IN THE JEJUNUM: A Case Study over Time Showing Progressive Degenerative Changes □ Margret S. Magid, Thomas A. Godwin, and Wenxin Zheng **663**

ABSTRACTS: Papers from the 41st Annual Meeting of the Paediatric Pathology Society **671**

ABSTRACTS: Papers and Posters from the 42nd Annual Meeting of the Paedriatic Pathology Society **699**

Pediatric Pathology & Laboratory Medicine

CONTENTS Volume 17, Number 5 1997

ORIGINAL ARTICLES

PRIMARY INTRACRANIAL GERM CELL TUMORS: Clinicopathologic Review of 32 Cases □ K. L. Salzman, A. M. Rojiani, J. Buatti, R. G. Quisling, R. B. Marcus, Jr., B. L. Maria, J. P. Mickle, and A. Kedar 713

QUANTITATIVE HISTOLOGIC FACTORS FOR GROUPING CHILDHOOD SUPRATENTORIAL NEUROGLIAL TUMORS □ F. H. Gilles, E. L. Sobel, A. Leviton, C. J. Tavaré, and E. T. Hedley-Whyte 729

PROGNOSIS FOR CHILDREN WITH SUPRATENTORIAL NEUROGLIAL TUMORS □ E. L. Sobel, F. H. Gilles, C. J. Tavaré, A. Leviton, and E. T. Hedley-Whyte 755

LANGERHANS CELL HISTIOCYTOSIS OF LYMPH NODES: A Morphological Assessment of 43 Biopsies □ Blaise E. Favara and Ann Steele 769

MORPHOMETRIC ANALYSIS OF PULMONARY DEVELOPMENT IN THE SHEEP FOLLOWING CREATION OF FETAL DIAPHRAGMATIC HERNIA □ J. Lipsett, J. C. Cool, S. C. Runciman, J. D. Kennedy, A. J. Martin, R. W. Byard, and W. D. A. Ford 789

QUANTITATIVE HISTOLOGIC FACTORS FOR GROUPING CHILDHOOD INFRATENTORIAL NEUROGLIAL TUMORS □ F. H. Gilles, E. L. Sobel, A. Leviton, C. J. Tavaré, E. T. Hedley-Whyte, L. Rorke, L. Adelman, and R. Sobel 809

Pediatric Pathology & Laboratory Medicine

CONTENTS Volume 17, Number 6 1997

PUBLISHER'S NOTE iii

ORIGINAL ARTICLES

DETECTION OF TERMINAL DEOXYNUCLEOTIDYL TRANSFERASE (TdT) IN NONHEMATOPOIETIC SMALL ROUND CELL TUMORS OF CHILDREN □ Roger C. Mathewson, Carl R. Kjeldsberg, and Sherrie L. Perkins 835

HISTOPATHOLOGIC FINDINGS IN THE LYMPHOID AND RETICULOENDOTHELIAL SYSTEM IN PEDIATRIC HIV INFECTION: A Postmortem Study □ Graciela Quijano, Mónica Siminovich, and Ricardo Drut 845

HEPATOBLASTOMA: The Indiana Experience with Preoperative Chemotherapy for Inoperable Tumors; Clinicopathological Considerations □ Stephen A. Heifetz, Matt French, Maria Correa, and Jay L. Grosfeld 857

HETEROGENEITY OF *MYCN* AMPLIFICATION IN A CHILD WITH STROMA-RICH NEUROBLASTOMA (GANGLIONEUROBLASTOMA) □ Adonis N. Lorenzana, Maria Zielenska, Paul Thorner, Blair Gerrie, Sheila Weitzman, and Jeremy Squire 875

EOSINOPHILIC INFILTRATION OF THE ENTERIC NEURAL PLEXUSES IN HIRSCHSPRUNG'S DISEASE □ A. Lowichik and A. G. Weinberg 885

ANALYSIS OF PLOIDY AND PROLIFERATIVE ACTIVITY IN CHILDHOOD NON-HODGKIN'S LYMPHOMA (NHL) AND HODGKIN'S DISEASE (HD) □ N. A. G. Coad, T. J. Jones, K. R. Muir, S. E. Parkes, K. Smith, F. Raafat, and J. R. Mann 893

CONGENITAL PARVOVIRUS INFECTION □ Hannes Vogel, Moyne Kornman, Suzanne Calamari Ledet, Lakshmy Rajagopalan, Larry Taber, and Kenneth McClain 903

(*continued*)

IMMUNOHISTOCHEMISTRY OF MEDULLOEPITHELIOMA AND NEURAL TUBE □ Maliheh Khoddami and Laurence E. Becker 913

DETECTION OF RESPIRATORY SYNCYTIAL VIRUS NUCLEIC ACID IN ARCHIVAL POSTMORTEM TISSUE FROM INFANTS □ Heather A. Cubie, Linda A. Duncan, Linda A. Marshall, and Nicholas M. Smith 927

CASE REPORTS

CRANIOPAGUS PARASITICUS: A Case Illustrating Its Relationship to Craniopagus Conjoined Twinning □ Deborah B. Aquino, Charles Timmons, Dennis Burns, and Amy Lowichik 939

INTRACARDIAC EPITHELIAL CYST ASSOCIATED WITH ESOPHAGEAL ATRESIA □ Irene Scheimberg, Simon Rose, and Marian Malone 945

PULMONARY ENDODERMAL TUMOR RESEMBLING FETAL LUNG: Report of a Case in a 14-Year-Old Girl □ Surendra P. Singh, Gail E. Besner, and Gail M. Schauer 951

CONGENITAL ALVEOLAR CAPILLARY DYSPLASIA: Rare Cause of Persistent Pulmonary Hypertension □ Sibylle Haraida, Hannelore Lochbühler, A. Heger, A. Nerlich, J. Diebold, Irmgard Wiest, J. Müller-Höcker, and U. Lõhrs 959

NEONATAL MENINGITIS AND MULTIPLE BRAIN ABSCESSES DUE TO *CITROBACTER DIVERSUS* □ Gary Tse, Meredith Silver, Hilary Whyte, and Venita Jay 977

LETTER TO THE EDITOR: Pluripotential Melanoblastoma: Author's Response □ Martha Cohen, Richardo Drut, R. O. C. Kaschula, and Colin Sinclair-Smith 983

LETTER TO THE EDITOR: Diagnosis of Chorioamnionitis □ Meredith M. Silver 984

LETTER TO THE EDITOR: Diagnosis of Chorioamnionitis □ K. H. von Hoeven and Stephen M. Factor 986

LETTER TO THE EDITOR: Embolism of Fetal Brain Tissue to the Lungs □ Ricardo Drut 987

LETTER TO THE EDITOR: Human Eosinophils Are Not Pigment-Laden Macrophages in Pseudomelanosis Duodeni □ Ann M. Dvorak 987

Following page 989

Title page to Volume 17
Contents of Volume 17
Author Index to Volume 17
Subject Index to Volume 17